



Patient: Test, patient **MRN:** Test123
DOB: Monday, June 06, 1994
Referring Provider:
Imaging Date: Wednesday, December 19, 2019

Retinal images for the patient above were taken and analyzed.
The results of the analysis are displayed below.

Right

Left



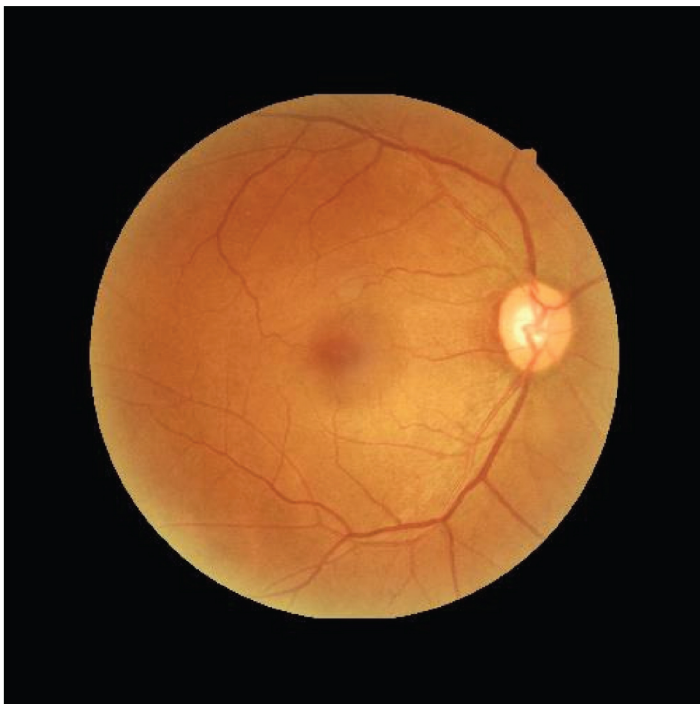

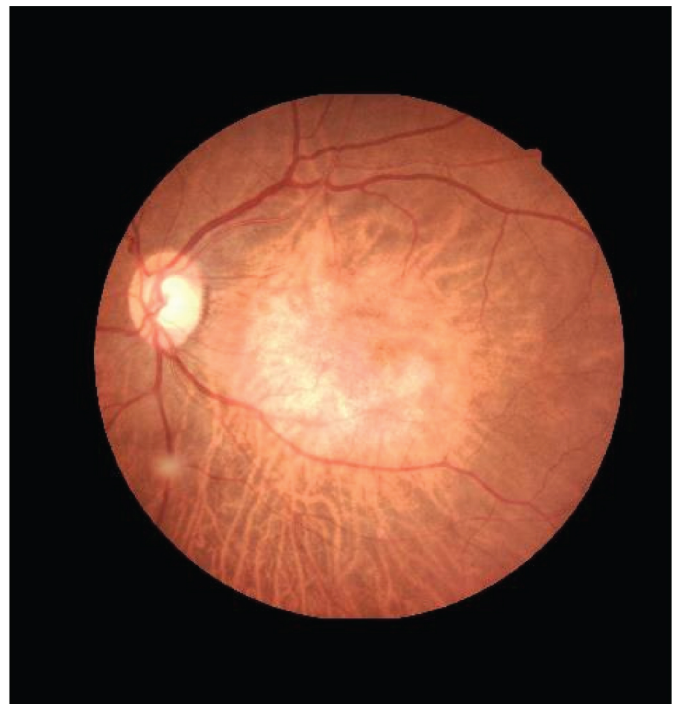

Image quality sufficient.

Right Analysis Consistent With:

- Diabetic Retinopathy not present
- Diabetic Macular Edema not present

Image quality sufficient.

Left Analysis Consistent With:

- Moderate Diabetic Retinopathy present
- Diabetic Macular Edema not present

insights by **verily**

Recommendation

Based on the International Classification of Diabetic Retinopathy and Diabetic Macular Edema guidance, you should consider referring the patient to a specialist for review, in adherence with your local clinical guidance.

WARNING: The thumbnail images contained in this report are representations of the full resolution images used by the analysis and are not diagnostic quality images. Do not base any treatment recommendations upon the images displayed on this report and correlate any findings clinically.

Powered by Optos**Advance**

Optos, PLC | Queensferry House, Carnegie Campus, Enterprise Way | Dunfermline, Scotland KY11 8GR, UK | 0808 100 4546